Salivary and lacrimal gland enlargement with serum immunoglobulin G4 elevation

Key message

Question: What diseases should be considered in a 15-year-old girl presenting enlarged lacrimal and salivary glands?

Finding: Laboratory tests revealed elevated IgG4 levels. A submandibular gland biopsy showed lymphoplasmacytic infiltration and more than 40 immunoglobulin G4 (IgG4)-positive cells per high-power field. The patient was diagnosed with IgG4-related disease.

Meaning: Although rare in children, IgG4-related disease should be considered a differential diagnosis in children with enlarged salivary and lacrimal glands.

A 15-year-old female was evaluated for a persistent mass on the neck for 9 months. The patient presented with xerostomia and a dry cough. She denied constitutional symptoms including, fever, hyperhidrosis, weight loss, and abdominal pain. Physical examination confirmed nontender swellings of both parotid and submandibular glands (Fig. 1A). Both eyelids showed erythematous swelling with enlarged lacrimal glands (Fig. 1B). Bean-sized cervical lymph nodes were palpable on the left side. Breath sounds did not decrease and had no crackles or friction rub. The liver and spleen were not palpable below the costal margin. Furthermore, the patient had no abdominal tenderness. The laboratory findings are shown in Table 1. Plain chest radiography showed a small amount of pleural effusion in the left lower lung field. A computed tomography (CT) scan of the neck identified enlargement of the submandibular, parotid, and sublingual glands with lymphadenopathy (Fig. 1C). Submandibular gland biopsy revealed chronic inflammation, lymphoplasmacytic infiltration, slender fibrotic tissue, and more than 40 IgG4-positive cells per high-power field without obliterative phlebitis (Fig. 1D).

Based on the history and clinical findings, which of the following is the most likely diagnosis?

- a. Sjögren syndrome
- b. IgG4-RD
- c. Systemic lupus erythematosus (SLE)
- d. Lymphoma

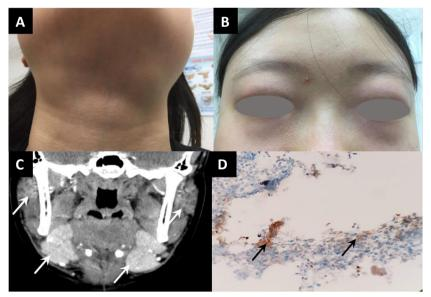

Fig. 1. (A) Red, swollen, palpebral lobes of the lacrimal glands were observed on the outer portions of the upper eyelids. (B) Swelling was noted in the bilateral submandibular regions of the patient's neck. (C) Coronal contrast-enhanced computed tomography scan demonstrated bilateral swelling of the submandibular and parotid glands (white arrows). (D) Histological findings of the submandibular glands. Immunohistochemical result showing IgG4-positive cells (black arrows) (>40 IgG4-positive cells/high-power field) (immunohistochemical stain, ×400).

Received: 28 July, 2020, Revised: 19 October, 2020, Accepted: 21 October, 2020

This is an open-access article distributed under the terms of the Creative Commons Attribution Non-Commercial License (http://creativecommons.org/licenses/bync/4.0/) which permits unrestricted non-commercial use, distribution, and reproduction in any medium, provided the original work is properly cited. Copyright © 2020 by The Korean Pediatric Society

Table 1. Laboratory values and reference ranges

Table 1, Eaboratory values and reference ranges		
Laboratory test	Patient values	Reference range
Hemoglobin (g/dL)	13.4	13-17
White blood cell (/µL)	12,800	4,000-10,000
Segmental neutrophil (%)	10.4	43-75
Lymphocyte (%)	22.7	24-45
Eosinophil (%)	63.2	0–6
Erythrocyte sedimentation rate (mm/hr)	120	0-13
C-reactive protein (mg/dL)	0.04	0-0.3
Amylase (IU/L)	65	41-134
Lipase (IU/L)	25	0-59
Rheumatoid factor (IU/L)	92	0-14
ANA	1:320	<1:40
Anti-dsDNA Ab (IU/mL)	63	<100
Anti-Ro/SS-A Ab	Negative	Negative
Anti-La/SS-B Ab	Negative	Negative
Anti-Sm Ab	Negative	Negative
Complement 3 (mg/dL)	40	90-180
Complement 4 (mg/dL)	3	10-40
Immunoglobulin G (mg/dL)	6,460	716-1,711
Immunoglobulin G1 (mg/dL)	1,690	315-855
Immunoglobulin G2 (mg/dL)	571	64-495
Immunoglobulin G3 (mg/dL)	95.8	23-196
Immunoglobulin G4 (mg/dL)	9,290	11-157

ANA, antinuclear antibody; Anti-Ro/SS-A Ab, anti-Sj gren-syndromerelated antigen A antibody; Anti-La/SS-B Ab, anti-Sj gren-syndromerelated antigen B antibody; Anti-Sm Ab, anti-Smith antibody.

Characteristics of patients with IgG4-RD

IgG4-RD is a recently recognized systemic immune-mediated fibroinflammatory condition caused by tumefactive lesions and infiltration of IgG4-bearing plasma cells that can affect several organs such as the salivary and lacrimal glands, pancreas, aorta, retroperitoneum, lung, and lymph nodes.¹⁾ Clinical features such as enlargement of the salivary and lacrimal glands, as observed in our patient, would be previously considered Mikulicz disease. However, according to the recent definition of IgG4-related sialadenitis.²⁾ The most common form of IgG4-RD is type 1 auto immune pancreatitis, but there are many other conditions that are considered manifestations of this disease, such as Mikulicz disease, lymphadenopathy, dacryoadenitis, chronic thyroiditis, interstitial pneumonia, sclerosing cholangitis, interstitial nephritis, aortitis, retroperitoneal fibrosis, and prostatitis.³⁾

Although the epidemiology of the disease is insufficiently described due to the lack of medical reports and broad array of symptoms, some demographic peculiarities have been found to stand out. Most patients are men over 50 years of age, which represents a discrepancy with other autoimmune diseases such as Sjögren syndrome and SLE.

Diagnosis of IgG4-RD is often delayed or unrecognized because of unawareness. In children, IgG4-RD is even more

uncommon and will subsequently lead to significantly delayed diagnosis or unrecognized disease. Therefore, knowledge and awareness of this disease are essential to prevent missing the diagnosis and subsequent delay of treatment, especially in children.

Biological mechanism underlying the elevated IgG4 levels in IgG4-RD

Although the pathogenesis of IgG4-RD has not been completely elucidated, it is known that cytokines such as interleukin (IL)-4, IL-5, and IL-13 produced by type 2 helper (Th2) T cells and regulatory T cells are involved in the elevation of IgG4 levels.¹⁾ The precise role of IgG4 in the pathogenesis of IgG4-RD remains unknown. Among the four subclasses of IgG, the least abundant is IgG4, ranging from 0.35 to 0.51 mg/mL.⁴⁾ The interactions of IgG4 with the Fc receptor and C1 are weaker than those of the other IgG subclasses.⁴⁾ Thus, IgG4 is less capable than the other subtypes in triggering immune responses such as phagocytic activation, antibody-dependent cellular cytotoxicity, and tissue damage caused by complement activation.⁵⁾ For these reasons, IgG4 is now thought to play a role in alleviating, rather than causing or aggravating the immune response. An emerging consensus is that elevated IgG4 levels in IgG4-RD may result from a down-regulatory response to primary processes such as Th2 cell activation.6)

Phenotypes of IgG4-RD

Unfortunately, the heterogeneity and multiorgan condition of these symptoms do not permit a clear and standardized identification, causing many delays and difficulties in the diagnosis. An attempt to identify distinct phenotypic groups is required to reduce diagnostic delays. Recently, a large cohort study was conducted in Japan,⁷ which showed that clinical manifestations of IgG4-RD could be divided into 4 phenotypes depending on organ involvement. The 4 phenotypes were as follows: group 1, pancreato-hepato-biliary disease; group 2, retroperitoneal fibrosis and/or aortitis; group 3, head and neck-limited disease; and group 4, classic Mikulicz syndrome with systemic involvement, accounting for 31%, 24%, 24%, and 22% of the IgG4-RD cases, respectively. It was also found that Asians and females are particularly predisposed to developing the head-andneck-limited disease. In our study, we considered our patient to be in the 'group 3' category. It should be noted that a more accurate diagnosis of IgG4-RD could be achieved through the classification of patient-specific phenotypes. In the future, it will be necessary to elucidate the etiology of IgG4-RD, subdivide each phenotype, and determine appropriate treatment and prognosis.

Patient outcome

The patient was prescribed prednisolone 50 mg/day (1 mg/kg) for 1 month, followed by 35 mg/day for seven months, and 10 mg/day thereafter. One month after starting treatment, the serum IgG4 concentration decreased to 356 mg/dL, and repeat plain chest radiography showed improvement of pleural effusion. At the 3-month follow-up, the sizes of both the salivary and lacrimal glands were significantly reduced. The erythematous swelling around both eyelids and dry mouth also improved. The patient had no recurrence of symptoms associated with IgG4-RD at the most recent 18-month follow-up.

Answer b. IgG4-RD

Ethics approval

This study was approved by the Seoul Medical Center's Institutional Review Board (SEOUL 2020-07-006).

Consent to patient

The authors obtained informed consent from the patient to publish this study.

Conflicts of interest

No potential conflicts of interest relevant to this article were reported.

Jinseok Lee, MD, Da-Eun Kim, MD, Jeong-Hwan Yang, MD, Misun Lim, MD, Hye Yung Yum, MD, PhD, JoongGon Kim, MD, PhD

Department of Pediatrics, Seoul Medical Center, Seoul, Korea

Corresponding author: JoongGon Kim, MD, PhD Department of Pediatrics, Seoul Medical Center, 156 Sinnae-ro, Jungnang-gu, Seoul 02053, Korea Email: jgkim@snu.ac.kr https://orcid.org/0000-0003-0187-9400

References

- 1. Stone JH, Zen Y, Deshpande V. IgG4-related disease. N Engl J Med 2012;366:539-51.
- Li W, Chen Y, Sun ZP, Cai ZG, Li TT, Zhang L, et al. Clinicopathological characteristics of immunoglobulin G4-related sialadenitis. Arthritis Res Ther 2015;17:186.
- Quattrocchio G, Roccatello D. IgG4-related nephropathy. J Nephrol 2016;29:487-93.
- 4. Aalberse RC, Schuurman J. IgG4 breaking the rules. Immunology 2002; 105:9-19.
- 5. Bindon CI, Hale G, Brüggemann M, Waldmann H. Human monoclonal IgG isotypes differ in complement activating function at the level of C4 as well as C1q. J Exp Med 1988;168:127-42.
- Mahajan VS, Mattoo H, Deshpande V, Pillai SS, Stone JH. IgG4-related disease. Annu Rev Pathol 2014;9:315-47.
- Wallace ZS, Zhang Y, Perugino CA, Naden R, Choi HK, Stone JH, et al. Clinical phenotypes of IgG4-related disease: an analysis of two international cross-sectional cohorts. Ann Rheum Dis 2019;78:406-12.

How to cite this article: Lee J, Kim DE, Yang JH, Lim M, Yum HY, Kim JG. Salivary and lacrimal gland enlargement with serum immunoglobulin G4 elevation. Clin Exp Pediatr 2021;64:93-5. https://doi.org/10.3345/cep.2020.01319